Review Article

Medical Progress

NONALCOHOLIC FATTY LIVER DISEASE

PAUL ANGULO, M.D.

ONALCOHOLIC fatty liver disease is an increasingly recognized condition that may progress to end-stage liver disease. The pathological picture resembles that of alcohol-induced liver injury, but it occurs in patients who do not abuse alcohol.^{1,2} A variety of terms have been used to describe this entity, including fatty-liver hepatitis, nonalcoholic Laënnec's disease, diabetes hepatitis, alcohol-like liver disease, and nonalcoholic steatohepatitis. Nonalcoholic fatty liver disease is becoming the preferred term, and it refers to a wide spectrum of liver damage, ranging from simple steatosis to steatohepatitis, advanced fibrosis, and cirrhosis. Steatohepatitis (nonalcoholic steatohepatitis) represents only a stage within the spectrum of nonalcoholic fatty liver disease. The clinical implications of nonalcoholic fatty liver disease are derived mostly from its common occurrence in the general population and its potential to progress to cirrhosis and liver failure. Nonalcoholic fatty liver disease should be differentiated from steatosis, with or without hepatitis, resulting from secondary causes (Table 1), because these conditions have distinctly different pathogeneses and outcomes.

EPIDEMIOLOGIC FEATURES

Risk Factors

Obesity, type 2 (non-insulin-dependent) diabetes mellitus, and hyperlipidemia are coexisting conditions frequently associated with nonalcoholic fatty liver disease. The reported prevalence of obesity in several series of patients with nonalcoholic fatty liver disease varied between 30 and 100 percent, the prevalence of type 2 diabetes varied between 10 and 75 percent, and the prevalence of hyperlipidemia varied between 20 and 92 percent.^{1,3-18} Some children with nonalcoholic fatty liver disease have type 1 diabetes mellitus.^{17,18} The prevalence of nonalcoholic fatty liver disease increases by a factor of 4.6 in obese people, defined as those with a body-mass index (the weight in kilograms divided by the square of the height in meters) of at least 30.19 Regardless of bodymass index, the presence of type 2 diabetes mellitus significantly increases the risk and severity of nonalcoholic fatty liver disease.^{20,21} Truncal obesity seems to be an important risk factor for nonalcoholic fatty liver disease, even in patients with a normal bodymass index.²² About half of patients with hyperlipidemia were found to have nonalcoholic fatty liver disease on ultrasound examination in one study.23 Hypertriglyceridemia rather than hypercholesterolemia may increase the risk of nonalcoholic fatty liver disease.23

A family history of steatohepatitis or cryptogenic cirrhosis has also been implicated as a risk factor for this disorder.²⁴ Nonalcoholic fatty liver disease may affect persons of any age and has been described in most racial groups. In most series, the typical patient with nonalcoholic fatty liver disease is a middle-aged woman,^{1,3-7,11,14} but some have found a higher prevalence of nonalcoholic fatty liver disease in males than in females.²⁵⁻²⁸

Prevalence

Nonalcoholic fatty liver disease affects 10 to 24 percent of the general population in various countries. The prevalence increases to 57.5 percent²⁵ to 74 percent^{19,26} in obese persons. Nonalcoholic fatty liver disease affects 2.6 percent of children²⁷ and 22.5 percent²⁷ to 52.8 percent²⁹ of obese children.

Nonalcoholic fatty liver disease is a common explanation for abnormal liver-test results in blood donors, and it is the cause of asymptomatic elevation of aminotransferase levels in up to 90 percent of cases once other causes of liver disease are excluded.³⁰ Nonalcoholic fatty liver disease is the most common cause of abnormal liver-test results among adults in the United States.³¹

The prevalence of nonalcoholic fatty liver disease in the United States is unknown, although a good estimate can be made from the known prevalences of obesity and type 2 diabetes mellitus in the general population. Obesity affects 22.5 percent of people 20 years of age or older.³² Steatosis is found in over two thirds of the obese population, regardless of diabetic status,²⁰ and in more than 90 percent of morbidly obese persons (those weighing more than 200

From the Division of Gastroenterology and Hepatology, Mayo Clinic and Foundation, Rochester, Minn. Address reprint requests to Dr. Angulo at the Division of Gastroenterology and Hepatology, Mayo Clinic and Foundation, 200 First St. SW, Rochester, MN 55905, or at angulohernandez. paul@mayo.edu.

NUTRITIONAL	Drugs*	METABOLIC OR GENETIC	OTHER
Protein-calorie malnutri- tion† Starvation† Total parenteral nutrition† Rapid weight loss† Gastrointestinal surgery for obesity†	Glucocorticoids† Synthetic estrogens† Aspirin‡ Calcium-channel blockers† Amiodarone§ Tamoxifen† Tetracycline‡ Methotrexate† Perhexiline maleate§ Valproic acid‡ Cocaine‡ Antiviral agents Zidovudine† Didanosine‡ Fialuridine‡	Lipodystrophy† Dysbetalipoproteinemia† Weber–Christian disease† Wolman's disease§ Cholesterol ester storage§ Acute fatty liver of preg- nancy‡	Inflammatory bowel disease† Small-bowel diverticulosis with bacterial overgrowth† Human immunodeficiency virus infection† Environmental hepatotoxins Phosphorus‡ Petrochemicals†‡ Toxic mushrooms† Organic solvents Bacillus cereus toxins‡

*This is a partial list of agents that produce fatty liver. Some drugs produce inflammation as well. The association of fatty liver with calcium-channel blockers and valproic acid is weak, whereas the association with amiodarone is strong. Drug-induced fatty liver may have no sequelae (e.g., cases caused by glucocorticoids) or can result in cirrhosis (e.g., cases caused by methotrexate and amiodarone).

[†]This factor predominantly causes macrovesicular steatosis (mostly owing to imbalance in the hepatic synthesis and export of lipids).

‡This factor predominantly causes microvesicular steatosis (mostly owing to defects in mitochondrial function).

\$This factor causes hepatic phospholipidosis (mostly owing to the accumulation of phospholipids in lysosomes).

percent of their ideal body weight).²¹ Steatohepatitis affects about 3 percent of the lean population (those weighing less than 110 percent of their ideal body weight), 19 percent of the obese population, and almost half of morbidly obese people.^{20,21} Hence, on the basis of the U.S. population in the year 2000,³³ an estimated 30.1 million obese adults in this country may have steatosis, and about 8.6 million may have steatohepatitis. Diabetes mellitus affects 7.8 percent of the U.S. adult population,³⁴ whereas about 50 percent (range, 21 to 78 percent)³⁵ of patients with diabetes (7.8 million people) have nonalcoholic fatty liver disease.

The association of diabetes and obesity may pose an added risk: among severely obese patients with diabetes, 100 percent were found to have at least mild steatosis, 50 percent had steatohepatitis, and 19 percent had cirrhosis.³⁶

The prevalence of nonalcoholic fatty liver disease in the United States seems to be substantially greater than the 1.8 percent prevalence of hepatitis C virus infection.³⁷ The figures, however, may underestimate the real prevalence of nonalcoholic fatty liver disease, since many patients are nonobese and nondiabetic, and the disease is increasingly diagnosed in children and adolescents.

CLINICAL MANIFESTATIONS

Clinical Features

Most patients with nonalcoholic fatty liver disease have no symptoms or signs of liver disease at the time of diagnosis, although many patients report fatigue or malaise and a sensation of fullness or discomfort on the right side of the upper abdomen. Hepatomegaly is the only physical finding in most patients. Acanthosis nigricans may be found in children with nonalcoholic fatty liver disease.^{17,18} Findings of chronic liver disease and diminished numbers of platelets suggest that advanced disease with cirrhosis is present. A high proportion of patients with cryptogenic cirrhosis share many of the clinical and demographic features of patients with nonalcoholic fatty liver disease,³⁸ suggesting that their cryptogenic cirrhosis is unrecognized nonalcoholic fatty liver disease.

Laboratory Abnormalities

Mildly to moderately elevated serum levels of aspartate aminotransferase, alanine aminotransferase, or both are the most common and often the only laboratory abnormality found in patients with nonalcoholic fatty liver disease. The ratio of aspartate aminotransferase to alanine aminotransferase is usually less than 1, but this ratio increases as fibrosis advances, leading to a loss of its diagnostic accuracy in patients with cirrhotic nonalcoholic fatty liver disease.¹⁴ Serum alkaline phosphatase, γ -glutamyltransferase, or both are above the normal range in many patients, although their degree of elevation is less than that seen in alcoholic hepatitis.^{4,5,11} Other abnormalities, including hypoalbuminemia, a prolonged prothrombin time, and hyperbilirubinemia, may be found in patients with cirrhotic-stage nonalcoholic fatty liver

1222 • N Engl J Med, Vol. 346, No. 16 • April 18, 2002 • www.nejm.org

disease. Elevated serum ferritin levels are found in half the patients,^{8,14} and increased transferrin saturation is found in 6 to 11 percent of patients.^{8,14,16} Hepatic iron index^{8,13,14,16} and the hepatic iron level,^{13,14,16} however, are usually in the normal range. It has been suggested that heterozygosity for the hemochromatosis (*HFE*) gene may be increased in nonalcoholic fatty liver disease and that hepatic iron overload may be associated with more severe liver disease.^{12,39} Clinical data from large numbers of patients, however, have shown that this is not always the case.^{13,14,16,40-42}

Imaging Studies

On ultrasonography, fatty infiltration of the liver produces a diffuse increase in echogenicity as compared with that of the kidneys. Regardless of the cause, cirrhosis has a similar appearance on ultrasonography. Ultrasonography has a sensitivity of 89 percent and a specificity of 93 percent in detecting steatosis and a sensitivity and specificity of 77 percent and 89 percent, respectively, in detecting increased fibrosis.⁴³

Fatty infiltration of the liver produces a low-density hepatic parenchyma on computed tomographic (CT) scanning. Steatosis is diffuse in most patients with nonalcoholic fatty liver disease, but occasionally, it is focal. Consequently, ultrasonography and CT scans may be misinterpreted as showing malignant liver masses.⁴⁴ In such cases, magnetic resonance imaging can distinguish space-occupying lesions from focal fatty infiltration (characterized by isolated areas of fat infiltration) or focal fatty sparing (characterized by isolated areas of normal liver).⁴⁵ Magnetic resonance spectroscopy allows a quantitative assessment of fatty infiltration of the liver.⁴⁶

Histologic Findings

Nonalcoholic fatty liver disease is histologically indistinguishable from the liver damage resulting from alcohol abuse. Liver-biopsy features include steatosis, mixed inflammatory-cell infiltration, hepatocyte ballooning and necrosis, glycogen nuclei, Mallory's hyaline, and fibrosis (Fig. 1). The presence of these features, alone or in combination, accounts for the wide spectrum of nonalcoholic fatty liver disease. Portal tracts are relatively spared from inflammation, although children with nonalcoholic fatty liver disease may show a predominance of portal inflammation as opposed to a lobular infiltrate.¹⁰ Mallory's hyaline is notably sparse or absent in children with nonalcoholic fatty liver disease.^{10,17,18} In some patients with cirrhosis, the features of steatosis and necroinflammatory activity may no longer be present.7,8

A finding of fibrosis in nonalcoholic fatty liver disease suggests more advanced and severe liver injury. According to a number of cross-sectional studies including a total of 673 liver biopsies,^{1,3,5-9,11,13-16} some degree of fibrosis is found in up to 66 percent of patients at the time of diagnosis, whereas severe fibrosis (septal fibrosis or cirrhosis) is found in 25 percent and well-established cirrhosis is found in 14 percent.

The combination of steatosis, infiltration by mononuclear cells or polymorphonuclear cells (or both), and hepatocyte ballooning and spotty necrosis is known as nonalcoholic steatohepatitis. Most patients with this type of nonalcoholic fatty liver disease have some degree of fibrosis, whereas Mallory's hyaline may or may not be present. The severity of steatosis can be graded on the basis of the extent of involved parenchyma (Table 2).⁴¹ A system that unifies the lesions of steatosis and necroinflammation into a "grade" and those of the types of fibrosis into a "stage" has recently been proposed (Table 2).⁴¹

PATHOGENESIS

The pathogenesis of nonalcoholic fatty liver disease has remained poorly understood since the earliest description of the disease. Much current thinking remains hypothetical, since the mechanism or mechanisms are still being worked out. It is not yet understood why simple steatosis develops in some patients, whereas steatohepatitis and progressive disease develop in others; differences in body-fat distribution or antioxidant systems, possibly in the context of a genetic predisposition, may be among the explanations.

A net retention of lipids within hepatocytes, mostly in the form of triglycerides, is a prerequisite for the development of nonalcoholic fatty liver disease. The primary metabolic abnormalities leading to lipid accumulation are not well understood, but they could consist of alterations in the pathways of uptake, synthesis, degradation, or secretion in hepatic lipid metabolism resulting from insulin resistance (Fig. 2A).

Insulin resistance is the most reproducible factor in the development of nonalcoholic fatty liver disease.63 The molecular pathogenesis of insulin resistance seems to be multifactorial, and several molecular targets involved in the inhibition of insulin action have been identified. These include Rad (ras associated with diabetes),64 which interferes with essential cell functions (growth, differentiation, vesicular transport, and signal transduction); PC-1 (a membrane glycoprotein that has a role in insulin resistance),65 which reduces insulin-stimulated tyrosine kinase activity; leptin,66 which induces dephosphorylation of insulin-receptor substrate-1; fatty acids,67 which inhibit insulin-stimulated peripheral glucose uptake; and tumor necrosis factor α ,⁶⁸ which down-regulates insulin-induced phosphorylation of insulin-receptor substrate-1 and reduces the expression of the insulindependent glucose-transport molecule Glut4. Insulin resistance leads to fat accumulation in hepatocytes by two main mechanisms: lipolysis and hyperinsulinemia (Fig. 2B).

Clinically significant amounts of dicarboxylic acids, which are potentially cytotoxic, can be formed by microsomal ω -oxidation. This pathway of fattyacid metabolism is closely related to mitochondrial β -oxidation and peroxisomal β -oxidation (Fig. 2C). Deficiency of the enzymes of peroxisomal β -oxidation has been recognized as an important cause of microvesicular steatosis and steatohepatitis.⁶⁹ Deficiency of acyl-coenzyme A oxidase disrupts the oxidation of very-long-chain fatty acids and dicarboxylic acids, leading to extensive microvesicular steatosis and steatohepatitis. Loss of this enzyme also causes sustained hyperactivation of peroxisome-proliferatoractivated receptor- α (PPAR- α), leading to transcriptional up-regulation of PPAR- α -regulated genes.⁶⁹ PPAR- α has been implicated in promoting hepatic synthesis of uncoupling protein-2, which is expressed in the liver of patients with nonalcoholic fatty liver disease.49

Increased intrahepatic levels of fatty acids provide a source of oxidative stress, which may in large part be responsible for the progression from steatosis to steatohepatitis to cirrhosis. Mitochondria are the main cellular source of reactive oxygen species, which may trigger steatohepatitis and fibrosis by three main mechanisms: lipid peroxidation, cytokine induction, and induction of Fas ligand (Fig. 2D).

Patients with steatohepatitis have ultrastructural mitochondrial lesions, including linear crystalline inclusions in megamitochondria.⁷⁰ This mitochondrial injury is absent in most patients with simple steatosis and in healthy subjects.⁷¹ Patients with steatohepatitis slowly resynthesize ATP in vivo after a fructose challenge, which causes acute hepatic ATP depletion.⁷² This impaired ATP recovery may reflect the mitochondrial injury found in patients with steatohepatitis.^{70,71}

Thus, although symptoms of liver disease rarely develop in patients with fatty liver who are obese, have diabetes, or have hyperlipidemia, the steatotic liver may be vulnerable to further injury when challenged by additional insults. This has led to the presumption that progression from simple steatosis to steatohepatitis and to advanced fibrosis results from two distinct events.⁷³ First, insulin resistance leads to the accumulation of fat within hepatocytes, and second, mitochondrial reactive oxygen species cause lipid

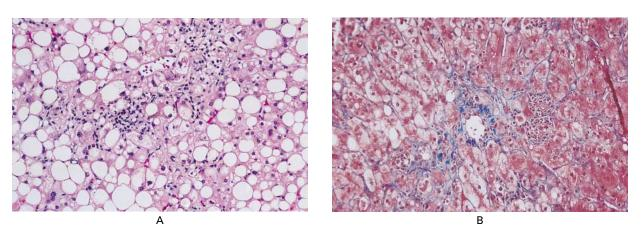

Figure 1. Characteristic Findings of Nonalcoholic Fatty Liver Disease on Liver-Biopsy Specimens.

Panel A shows steatosis (predominantly macrovesicular), an inflammatory infiltrate, Mallory's hyaline, and hepatocyte ballooning (hematoxylin and eosin, ×200). Steatosis is present predominantly as macrovesicular fat, although some hepatocytes may have an admixture of microvesicular steatosis. Fatty infiltration, when mild, is typically concentrated in acinar zone 3, whereas moderate-to-severe fatty infiltration has a more diffuse distribution. The inflammatory infiltrate usually consists of mixed neutrophils and lymphocytes and predominates in zone 3. Ballooning degeneration of hepatocytes results from the accumulation of intracellular fluid and is characterized by swollen cells, typically in zone 3 near the steatotic hepatocytes. Mallory's hyaline is found in about half of adult patients with nonalcoholic fatty liver disease and is usually located in ballooned hepatocytes in zone 3, but it is neither unique nor specific to nonalcoholic fatty liver disease. Panel B shows perivenular fibrosis as well as pericellular and perisinusoidal fibrosis in zone 3 (Masson's trichrome, ×200). The pattern of fibrosis is one of the characteristic features of nonalcoholic fatty liver disease. Collagen is first laid down in the pericellular space around the central vein and in the perisinusoidal region in zone 3. In some areas, the collagen invests single cells in a pattern referred to as "chicken wire" fibrosis, as described in alcohol-induced liver damage. This pattern of fibrosis shelps to distinguish nonalcoholic fatty liver disease from other forms of liver disease in which fibrosis shows an initial portal distribution.

1224 · N Engl J Med, Vol. 346, No. 16 · April 18, 2002 · www.nejm.org

TABLE 2. GRADING AND STAGING THE HISTOPATHOLOGICAL	
Lesions of Nonalcoholic Fatty Liver Disease.*	

Grading for steatosis

- Grade 1: <33% of hepatocytes affected
- Grade 2: 33% to 66% of hepatocytes affected
- Grade 3: >66% of hepatocytes affected

Grading for steatohepatitis

Grade 1, mild

- Steatosis: predominantly macrovesicular, involves up to 66% of lobules Ballooning: occasionally observed; zone 3 hepatocytes
- Lobular inflammation: scattered and mild acute inflammation (polymorphonuclear cells) and occasional chronic inflammation (mononuclear cells)

Portal inflammation: none or mild

- Grade 2, moderate
 - Steatosis: any degree; usually mixed macrovesicular and microvesicular Ballooning; obvious and present in zone 3
 - Lobular inflammation: polymorphonuclear cells may be noted in association with ballooned hepatocytes; pericellular fibrosis; mild chronic inflammation may be seen

Portal inflammation: mild to moderate

- Grade 3, severe
- Steatosis: typically involves >66% of lobules (panacinar); commonly mixed steatosis

Ballooning: predominantly zone 3; marked

- Lobular inflammation: scattered acute and chronic inflammation; polymorphonuclear cells may be concentrated in zone 3 areas of ballooning and perisinusoidal fibrosis Portal inflammation: mild to moderate
- Fortal initialititation: mild to modera

Staging for fibrosis

Stage 1: zone 3 perivenular, perisinusoidal, or pericellular fibrosis; focal or extensive

Stage 2: as above, with focal or extensive periportal fibrosis

Stage 3: bridging fibrosis, focal or extensive

Stage 4: cirrhosis

*Adapted from Brunt et al.41 with the permission of the publisher.

peroxidation, cytokine induction, and the induction of Fas ligand.

DIAGNOSIS

The diagnosis of nonalcoholic fatty liver disease is usually suspected in persons with asymptomatic elevation of aminotransferase levels, radiologic findings of fatty liver, or unexplained persistent hepatomegaly. The clinical diagnosis and liver tests have a poor predictive value with respect to histologic involvement.⁷⁴ Imaging studies, although of help in determining the presence and amount of fatty infiltration of the liver, cannot be used to accurately determine the severity of liver damage. The clinical suspicion of nonalcoholic fatty liver disease and its severity can only be confirmed with a liver biopsy.

The diagnosis of nonalcoholic fatty liver disease requires the exclusion of alcohol abuse as the cause of liver disease; a daily intake as low as 20 g in females and 30 g in males may be sufficient to cause alcohol-induced liver disease in some patients (350 ml [12 oz] of beer, 120 ml [4 oz] of wine, and 45 ml [1.5 oz] of hard liquor each contain 10 g of alcohol).⁷⁵⁻⁷⁷ Other causes, such as viruses, autoimmune responses, metabolic or hereditary factors, and drugs or toxins, should be ruled out. The decision on how extensive the serologic workup should be must be individualized. Specific laboratory test results, along with a number of histologic findings on liver biopsy, make the diagnosis of liver diseases with these other causes straightforward in most cases.

Role of Liver Biopsy

Liver biopsy remains the best diagnostic tool for confirming nonalcoholic fatty liver disease, as well as the most sensitive and specific means of providing important prognostic information. Liver biopsy is also useful to determine the effect of medical treatment, given the poor correlation between histologic damage and the results of liver tests or imaging studies.

Some factors can help to identify patients with nonalcoholic fatty liver disease in whom the liver biopsy may provide the most prognostic information. An age of 45 years or more, the presence of obesity or type 2 diabetes mellitus, and a ratio of aspartate aminotransferase to alanine aminotransferase of 1 or greater are noteworthy indicators of advanced liver fibrosis (Table 3).¹⁴ In the subgroup of overweight patients with a body-mass index over 25, older age, higher body-mass index, and higher levels of alanine aminotransferase and triglycerides are also indicators of more advanced liver fibrosis.¹⁶ In severely obese patients with a body-mass index of more than 35, an index of insulin resistance of more than 5, systemic hypertension, and an elevated alanine aminotransferase level correlate strongly with the presence of steatohepatitis, whereas hypertension and raised levels of alanine aminotransferase and C-peptide suggest the presence of advanced fibrosis.78

NATURAL HISTORY

The natural history of nonalcoholic fatty liver disease is not well defined, but it seems to be determined by the severity of histologic damage. In five series, 54 of 257 patients with nonalcoholic fatty liver disease underwent liver biopsy during an average follow-up of 3.5 to 11 years.^{6-9,16} Of these patients, 28 percent had progression of liver damage, 59 percent had essentially no change, and 13 percent had improvement or resolution of liver injury. Progression from steatosis to steatohepatitis^{26,79} and to more advanced fibrosis^{6,79,16} or cirrhosis^{6-8,16} has been recognized in several cases. Some of the few deaths that occurred among the 257 patients were liver-related, including one from hepatocellular cancer. Thus, many patients with nonalcoholic fatty liver disease have a

N Engl J Med, Vol. 346, No. 16 · April 18, 2002 · www.nejm.org · 1225

relatively benign course, whereas in some others, the disease progresses to cirrhosis and its complications.

Patients found to have pure steatosis on liver biopsy seem to have the best prognosis within the spectrum of nonalcoholic fatty liver disease,9 whereas features of steatohepatitis or more advanced fibrosis are associated with a worse prognosis.^{7,13,16} In one study,¹⁶ progression of liver fibrosis occurred only in patients with necrosis and inflammatory infiltration on liver biopsy. In another study,13 36 percent of patients with nonalcoholic fatty liver disease died after a mean follow-up of 8.3 years; liver-related diseases were the second most common cause of death, exceeded only by cancer. There was a trend toward more liver-related deaths among patients with steatohepatitis, which can be explained by the higher prevalence of cirrhosis among these patients.13 Some data suggest that the coexistence of steatosis with other liver diseases, such as hepatitis C virus infection, could increase the risk of progression of the liver disease.⁸⁰

The natural history of cirrhosis resulting from non-

alcoholic fatty liver disease has not been completely defined. In a recent study,⁸¹ only 2.9 percent of 546 liver-transplantation procedures performed in a single center were for end-stage steatohepatitis. This suggests that although nonalcoholic fatty liver disease is common, only a minority of patients will require liver transplantation.

One of the shortcomings of studies on the natural history of nonalcoholic fatty liver disease^{6-9,13,16} is that patients who subsequently underwent liver biopsy and who underwent long-term follow-up were highly selected. Population-based studies will better define the natural history of this condition.

MANAGEMENT

Associated Conditions

In patients with diabetes mellitus or hyperlipidemia, good metabolic control is always recommended, but it is not always effective in reversing nonalcoholic fatty liver disease. Improvement in liver-test

Figure 2 (pages 1227 and 1228). Possible Mechanisms of Pathogenesis of Nonalcoholic Fatty Liver Disease.

As shown in Panel A, hepatic fatty acids are normally esterified into triglycerides, some of which are exported out of hepatocytes as very-low-density lipoproteins (VLDL). The increased level of lipids, mostly in the form of triglycerides, within hepatocytes in patients with nonalcoholic fatty liver disease results from an imbalance between the enzyme systems that promote the uptake and synthesis of fatty acids and those that promote the oxidation and export of fatty acids.

In Panel B, insulin resistance (owing to inhibition of tumor necrosis factor α [TNF- α], Rad, PC-1, eptin, and fatty acids) leads to the accumulation of fat in hepatocytes by two main mechanisms: lipolysis, which increases circulating fatty acids, and hyperinsulinemia. Increased uptake of fatty acids by hepatocytes leads to mitochondrial β -oxidation overload, with the consequent accumulation of fatty acids within hepatocytes. Fatty acids are substrates and inducers of the microsomal lipoxygenases cytochrome P-450 2E1 and 4A.^{47,48} The level of cytochrome P-450 2E1 is invariably increased in the liver of patients with steatohepatitis and may result in the production of free oxygen radicals capable of inducing lipid peroxidation of hepatocyte membranes.⁴⁷ Extensive lipid peroxidation is also observed in transgenic mice in which the cytochrome P-450 2E1 gene has been knocked out, suggesting that cytochrome P-450 4A enzymes may have the principal role.⁴⁸ Hyperinsulinemia resulting from insulin resistance increases the synthesis of fatty acids in hepatocytes by increasing glycolysis and favors the accumulation of triglycerides within hepatocytes by decreasing hepatic production of a polipoprotein B-100.

Panel C shows the relation between microsomal ω -oxidation, peroxisomal β -oxidation, and mitochondrial β -oxidation, as well as the regulatory role of peroxisome-proliferator-activated receptor α (PPAR- α) ligand. Microsomal ω -oxidation of fatty acids generates dicarboxylic fatty acids, which are further degraded by peroxisomal β -oxidation. Peroxisomal β -oxidation generates chain-shortened acyl-coenzyme A. Very-long-chain fatty acids are converted to acyl-coenzyme A by the action of acyl-coenzyme A synthetase. Acyl-coenzyme A serves as a substrate for peroxisomal oxidation, but if left unmetabolized, it functions as a PPAR- α ligand. PPAR- α controls the induction of genes involved in microsomal, peroxisomal, and mitochondrial fatty-acid oxidation systems in liver, and it may also promote hepatic synthesis of uncoupling protein-2.⁴⁹ The role of this protein in the pathogenesis of nonalcoholic fatty liver disease remains uncertain. It may help inhibit hepatocyte apoptosis, but it may also increase the vulnerability of fatty hepatocytes to subsequent injury when exposed to secondary insults such as endotoxin or TNF- α .⁴⁹⁻⁵¹

In Panel D, mitochondrial reactive oxygen species promote progression from steatosis to steatohepatitis and fibrosis by three main mechanisms: lipid peroxidation, cytokine induction, and Fas ligand induction. Reactive oxygen species trigger lipid peroxidation, which causes cell death and releases malondialdehyde (MDA) and 4-hydroxynonenal (HNE).⁵² MDA and HNE cause cell death; crosslink proteins, leading to the formation of Mallory's hyaline⁵³; and activate stellate cells, promoting collagen synthesis.⁵⁴ HNE has chemotactic activity for neutrophils, promoting tissue inflammation.⁵⁵ Reactive oxygen species also induce the formation of the cytokines TNF- α , transforming growth factor β (TGF- β), and interleukin-8. TNF- α and TGF- β cause caspase activation and hepatocyte death.^{56,57} TGF- β activates collagen synthesis by stellate cells⁵⁴ and activates tissue transglutaminase, which cross-links cytoskeletal proteins, promoting the formation of Mallory's hyaline. Interleukin-8 is a potent chemoattractant for human neutrophils.⁵⁹ Mitochon-drial reactive oxygen species cause expression of the Fas ligand in hepatocytes, which normally express the membrane receptor Fas.⁶² The Fas ligand on one hepatocyte can then interact with Fas on another hepatocyte, causing fractional killing.

1226 · N Engl J Med, Vol. 346, No. 16 · April 18, 2002 · www.nejm.org

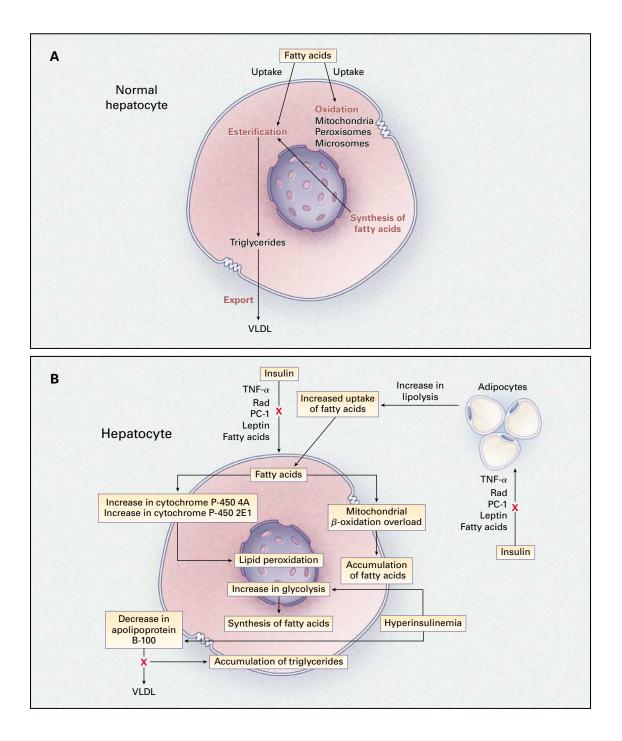

results is almost universal in obese adults^{26,79,82-84} and children^{17,29,85} after weight reduction. The degree of fatty infiltration usually decreases with weight loss in most patients, although the degree of necroinflammation and fibrosis may worsen.^{26,79,83,84,86,87} The rate of weight loss is important and may have a critical

role in determining whether liver histologic findings will improve or worsen. In patients with a high degree of fatty infiltration, rapid weight loss may promote necroinflammation, portal fibrosis, and bile stasis.^{26,79,86} A weight loss of about 500 g per week in children^{29,85} and 1600 g per week in adults⁷⁹ has

N Engl J Med, Vol. 346, No. 16 · April 18, 2002 · www.nejm.org · 1227

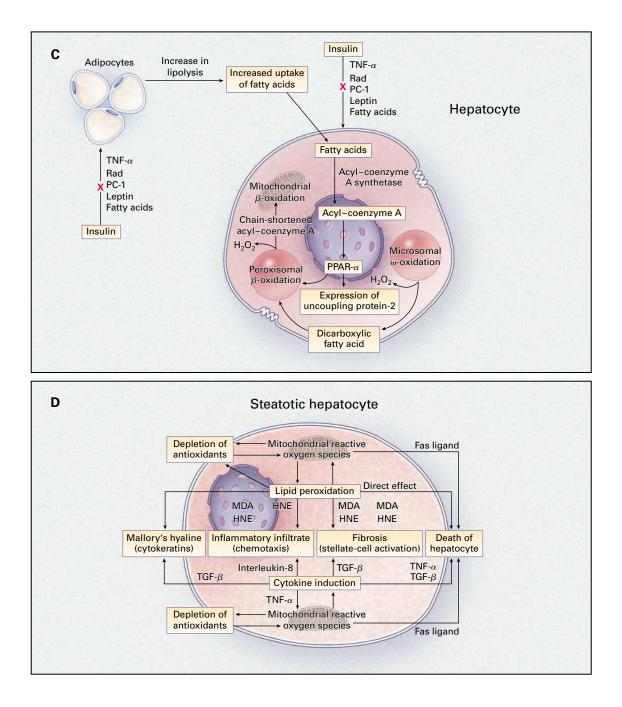

been advocated. Nevertheless, the most effective rate and degree of weight loss still have to be established.

Drug Therapy

No medications have been proved to directly reduce or reverse liver damage independently of weight loss, but such medications would be desirable. Only small pilot studies lasting one year or less have been reported to date. Gemfibrozil,⁸⁸ vitamin E (α -tocopherol),⁸⁹ and metformin⁹⁰ have been shown to improve liver-test results. Ursodiol,⁹¹ betaine,⁹² vitamin E,⁹³ and the thiazolidinedione troglitazone⁹⁴ led to improvement in liver-test results as well as histologic findings. These medications deserve further evaluation in carefully controlled clinical trials that have sufficient statistical power and include clinically rel-

1228 · N Engl J Med, Vol. 346, No. 16 · April 18, 2002 · www.nejm.org

TABLE 3. Adjusted Odds Ratios for Severe Fibrosis
(Septal Fibrosis or Cirrhosis).*

RISK FACTOR	Odds Ratio (95% CI)
Age ≥45 yr	5.6 (1.5-21.7)
Obesity (body-mass index ≥30)	4.3 (1.4-13.8)
Aspartate aminotransferase: alanine aminotransferase ratio >1	4.3 (1.5–12)
Type 2 diabetes mellitus	3.5 (1.2-9.8)

*Adapted from Angulo et al.¹⁴ with the permission of the publisher. CI denotes confidence interval.

evant end points. Troglitazone has been removed from the market because of its potential hepatotoxicity.

General Recommendations

An attempt at gradual weight loss along with appropriate control of serum glucose and lipid levels is a useful first step. Perhaps these should be the only treatment recommendations for patients with nonalcoholic fatty liver disease with pure steatosis and no evidence of necroinflammation or fibrosis.

Since most patients who have problems from nonalcoholic fatty liver disease have steatohepatitis,^{7,13,16} treatment is more likely to be aimed at those with steatohepatitis. Patients with steatohepatitis, particularly those with fibrosis on liver biopsy, should be monitored closely, with more careful metabolic control, and be offered enrollment in clinical trials.

Many patients with cirrhotic-stage nonalcoholic fatty liver disease have coexisting conditions that reduce the usefulness of liver transplantation. Nevertheless, for the patient with decompensated cirrhosis, liver transplantation is a potential therapeutic alternative. Nonalcoholic fatty liver disease, however, may recur in the allograft⁸¹ or develop after liver transplantation for cryptogenic cirrhosis.⁹⁵

CONCLUSIONS

Nonalcoholic fatty liver disease affects a large proportion of the world's population. Insulin resistance and oxidative stress have critical roles in the pathogenesis of nonalcoholic fatty liver disease. Liver biopsy remains the most sensitive and specific means of providing important prognostic information. Simple steatosis may have the best prognosis within the spectrum of nonalcoholic fatty liver disease, but it has the potential to progress to steatohepatitis, fibrosis, and even cirrhosis. No effective medical therapy is currently available for all patients with nonalcoholic fatty liver disease. Weight reduction, when achieved and sustained, may improve the liver disease. Pharmacologic therapy aimed at the underlying liver disease holds promise. However, questions remain regarding the use of drug therapy and the effect of recommended dietary measures. Liver transplantation is a therapeutic alternative for some patients with decompensated, end-stage nonalcoholic fatty liver disease, but nonalcoholic fatty liver disease may recur or develop after liver transplantation.

I am indebted to Dr. Gregory J. Gores, Dr. John J. Poterucha, and Dr. Kelly W. Burak, Division of Gastroenterology and Hepatology, for their critical reading of the manuscript, and to Dr. Lydia Petrovic, Department of Laboratory Medicine and Pathology, for providing the histologic photographs.

REFERENCES

1. Ludwig J, Viggiano TR, McGill DB, Oh BJ. Nonalcoholic steatohepatitis: Mayo Clinic experiences with a hitherto unnamed disease. Mayo Clin Proc 1980;55:434-8.

2. Schaffner F, Thaler H. Nonalcoholic fatty liver disease. Prog Liver Dis 1986;8:283-98.

3. Adler M, Schaffner F. Fatty liver hepatitis and cirrhosis in obese patients. Am J Med 1979;67:811-6.

 Itoh S, Yougel T, Kawagoe K. Comparison between nonalcoholic steatohepatitis and alcoholic hepatitis. Am J Gastroenterol 1987;82:650-4.
 Diehl AM, Goodman Z, Ishak KG. Alcohollike liver disease in nonalcoholics: a clinical and histologic comparison with alcohol-induced liver disease. Gastroenterology 1988;95:1056-62.

6. Lee RG. Nonalcoholic steatohepatitis: a study of 49 patients. Hum Pathol 1989;20:594-8.

7. Powell EE, Cooksley WG, Hanson R, Searle J, Halliday JW, Powell LW. The natural history of nonalcoholic steatohepatitis: a follow-up study of forty-two patients for up to 21 years. Hepatology 1990;11:74-80.

8. Bacon BR, Farahvash MJ, Janney CG, Neuschwander-Tetri BA. Nonalcoholic steatohepatitis: an expanded clinical entity. Gastroenterology 1994; 107:1103-9.

9. Teli MR, James OFW, Burt AD, Bennett MK, Day CP. The natural history of nonalcoholic fatty liver: a follow-up study. Hepatology 1995;22: 1714-9.

10. Baldridge AD, Peres-Atayde AR, Graeme-Cook F, Higgins L, Lavine JE. Idiopathic steatohepatitis in childhood: a multicenter retrospective study. J Pediatr 1995;127:700-4.

11. Pinto HC, Baptista A, Camilo ME, Valente A, Saragoca A, de Moura MC. Nonalcoholic steatohepatitis: clinicopathological comparison with alcoholic hepatitis in ambulatory and hospitalized patients. Dig Dis Sci 1996;41:172-9.

12. George DK, Goldwurm S, MacDonald GA, et al. Increased hepatic iron concentration in nonalcoholic steatohepatitis is associated with increased fibrosis. Gastroenterology 1998;114:311-8.

13. Matteoni CA, Younossi ZM, Gramlich T, Boparai N, Liu YC, Mc-Cullough AJ. Nonalcoholic fatty liver disease: a spectrum of clinical and pathological severity. Gastroenterology 1999;116:1413-9.

14. Angulo P, Keach JC, Batts KP, Lindor KD. Independent predictors of liver fibrosis in patients with nonalcoholic steatohepatitis. Hepatology 1999;30:1356-62.

15. Knobler H, Schattner A, Zhornicki T, et al. Fatty liver — an additional and treatable feature of the insulin resistance syndrome. QJM 1999;92:73-

16. Ratziu V, Giral P, Charlotte F, et al. Liver fibrosis in overweight patients. Gastroenterology 2000;118:1117-23.

17. Rashid M, Roberts EA. Nonalcoholic steatohepatitis in children. I Pediatr Gastroenterol Nutr 2000:30:48-53.

18. Manton ND, Lipsett J, Moore DJ, Davidson GP, Bourne AJ, Couper RTL. Non-alcoholic steatohepatitis in children and adolescents. Med J Aust 2000;173:476-9.

19. Bellentani S, Saccoccio G, Masutti F, et al. Prevalence of and risk factors for hepatic steatosis in northern Italy. Ann Intern Med 2000;132:112-7

20. Wanless IR, Lentz JS. Fatty liver hepatitis (steatohepatitis) and obesi-

N Engl J Med, Vol. 346, No. 16 · April 18, 2002 · www.nejm.org · 1229

ty: an autopsy study with analysis of risk factors. Hepatology 1990;12: 1106-10.

21. Silverman JF, O'Brien KF, Long S, et al. Liver pathology in morbidly obese patients with and without diabetes. Am J Gastroenterol 1990;85: 1349-55.

22. Ruderman N, Chisholm D, Pi-Sunyer X, Schneider S. The metabolically obese, normal-weight individual revisited. Diabetes 1998;47:699-713.
23. Assy N, Kaita K, Mymin D, Levy C, Rosser B, Minuk G. Fatty infiltration of liver in hyperlipidemic patients. Dig Dis Sci 2000;45:1929-34.

24. Struben VMD, Hespenheide EE, Caldwell SH. Nonalcoholic steatohepatitis and cryptogenic cirrhosis within kindreds. Am J Med 2000;108: 9-13.

25. Nomura H, Kashiwagi S, Hayashi J, Kajiyama W, Tani S, Goto M. Prevalence of fatty liver in a general population of Okinawa, Japan. Jpn J Med 1988;27:142-9.

26. Luyckx FH, Desaive C, Thiry A, et al. Liver abnormalities in severely obese subjects: effect of drastic weight loss after gastroplasty. Int J Obes Relat Metab Disord 1998;22:222-6.

27. Tominaga K, Kurata JH, Chen YK, et al. Prevalence of fatty liver in Japanese children and relationship to obesity: an epidemiological ultrasonographic survey. Dig Dis Sci 1995;40:2002-9.

28. Oshibuchi M, Nishi F, Sato M, Ohtake H, Okuda K. Frequency of abnormalities detected by abdominal ultrasound among Japanese adults. J Gastroenterol Hepatol 1991;6:165-8.

29. Franzese A, Vajro P, Argenziano A, et al. Liver involvement in obese children: ultrasonography and liver enzyme levels at diagnosis and during follow-up in an Italian population. Dig Dis Sci 1997;42:1428-32.

30. Daniel S, Ben-Menachem T, Vasudevan G, Ma CK, Blumenkehl M. Prospective evaluation of unexplained chronic liver transaminase abnormalities in asymptomatic and symptomatic patients. Am J Gastroenterol 1999; 94:3010-4.

31. Clark JM, Brancati FL, Diehl AME. Nonalcoholic fatty liver disease: the most common cause of abnormal liver enzymes in the U.S. population. Gastroenterology 2001;120:Suppl:A-65. abstract.

32. Flegal KM, Carroll MD, Kuczmarski RJ, Johnson CL. Overweight and obesity in the United States: prevalence and trends, 1960-1994. Int J Obes Relat Metab Disord 1998;22:39-47.

Profiles of general demographic characteristics: 2000 Census of population and housing. Washington, D.C.: Bureau of the Census, May 2001.
 Harris MI, Flegal KM, Cowie CC, et al. Prevalence of diabetes, im-

34. Harris MI, Fiegal KM, Cowie CC, et al. Prevalence of diabetes, impaired fasting glucose, and impaired glucose tolerance in U.S. adults: the Third National Health and Nutrition Examination Survey, 1988-1994. Diabetes Care 1998;21:518-24.

35. Creutzfeldt W, Frerichs H, Sickinger K. Liver diseases and diabetes mellitus. Prog Liver Dis 1970;3:371-407.

36. Silverman JE, Pories WJ, Caro JE. Liver pathology in diabetes mellitus and morbid obesity: clinical, pathological and biochemical considerations. Pathol Annu 1989;24:275-302.

37. Alter MJ, Kruszon-Moran D, Nainan OV, et al. The prevalence of hepatitis C virus infection in the United States, 1988 through 1994. N Engl J Med 1999;341:556-62.

38. Caldwell SH, Oelsner DH, Iezzoni JC, Hespenheide EE, Battle EH, Driscoll CJ. Cryptogenic cirrhosis: clinical characterization and risk factors for underlying disease. Hepatology 1999;29:664-9.

39. Bonkovsky HL, Jawaid Q, Tortorelli K, et al. Non-alcoholic steatohepatitis and iron: increased prevalence of mutations of the HFE gene in nonalcoholic steatohepatitis. J Hepatol 1999;31:421-9.

40. Mendler MH, Turlin B, Moirand R, et al. Insulin resistance-associated hepatic iron overload. Gastroenterology 1999;117:1155-63.

41. Brunt EM, Janney CG, Di Bisceglie AM, Neuschwander-Tetri BA, Bacon BR. Nonalcoholic steatohepatitis: a proposal for grading and staging

the histological lesions. Am J Gastroenterol 1999;94:2467-74.

42. Younossi ZM, Gramlich T, Bacon BR, et al. Hepatic iron and nonal-coholic fatty liver disease. Hepatology 1999;30:847-50.

43. Joseph AE, Saverymuttu SH, al-Sam S, Cook MG, Maxwell JD. Comparison of liver histology with ultrasonography in assessing diffuse parenchymal liver disease. Clin Radiol 1991;43:26-31.

44. Debaere C, Rigauts H, Laukens P. Transient focal fatty liver infiltration mimicking liver metastasis. J Belge Radiol 1998;81:174-5.

45. Mitchell DG. Focal manifestations of diffuse liver disease at MR imaging. Radiology 1992;185:1-11.

46. Longo R, Pollesello P, Ricci C, et al. Proton MR spectroscopy in quantitative in vivo determination of fat content in human liver steatosis. J Magn Reson Imaging 1995;5:281-5.

47. Weltman MD, Farrell GC, Hall P, Ingelman-Sundberg M, Liddle C. Hepatic cytochrome P450 2E1 is increased in patients with nonalcoholic steatohepatitis. Hepatology 1998;27:128-33.

48. Leclercq IA, Farrell GC, Field J, Bell DR, Gonzalez FJ, Robertson GR. CYP2E1 and CYP4A as microsomal catalysts of lipid peroxides in murine nonalcoholic steatohepatitis. J Clin Invest 2000;105:1067-75.

49. Chavin KD, Yang SQ, Lin HZ, et al. Obesity induces expression of uncoupling protein-2 in hepatocytes and promotes liver ATP depletion. J Biol Chem 1999;274:5692-700.

50. Yang SQ, Lin HZ, Lane MD, Clemens M, Diehl AM. Obesity increases sensitivity to endotoxin liver injury: implications for the pathogenesis of steatohepatitis. Proc Natl Acad Sci U S A 1997;94:2557-62.

51. Faggioni R, Fantuzzi G, Gabay C, et al. Leptin deficiency enhances sensitivity to endotoxin-induced lethality. Am J Physiol 1999;276:R136-R142.

52. Esterbauer H, Schaur RJ, Zollner H. Chemistry and biochemistry of 4-hydroxynonenal, malonaldehyde and related aldehydes. Free Radic Biol Med 1991;11:81-128.

53. Zatloukal K, Bock G, Rainer I, Denk H, Weber K. High molecular weight components are main constituents of Mallory bodies isolated with fluorescence activated cell sorter. Lab Invest 1991;64:200-6.

54. Leonarduzzi G, Scavazza A, Biasi F, et al. The lipid peroxidation end product 4-hydroxy-2,3-nonenal up-regulates transforming growth factor β 1 expression in the macrophage lineage: a link between oxidative injury and fibrosclerosis. FASEB J 1997;11:851-7.

55. Curzio M, Esterbauer H, Dianzani MU. Chemotactic activity of hydroxyalkenals on rat neutrophils. Int J Tissue React 1985;7:137-42.56. Higuchi M, Aggarwal BB, Yeh ETH. Activation of CPP32-like pro-

56. Higuchi M, Aggarwal BB, Yeh ETH. Activation of CPP32-like protease in tumor necrosis factor-induced apoptosis is dependent on mitochondrial function. J Clin Invest 1997;99:1751-8.

57. Inayat-Hussain SH, Couet C, Cohen GM, Cain K. Processing/activation of CPP32-like proteases is involved in transforming growth factor β 1-induced apoptosis in rat hepatocytes. Hepatology 1997;25:1516-26.

58. Yoshimura T, Matsushima K, Tanaka S, et al. Purification of a human monocyte-derived neutrophil chemotactic factor that has peptide sequence similarity to other host defense cytokines. Proc Natl Acad Sci U S A 1987; 84:9233-7

59. Lancaster JR Jr, Laster SM, Gooding LR. Inhibition of target cell mitochondrial electron transfer by tumor necrosis factor. FEBS Lett 1989; 248:169-74.

60. Watson AM, Poloyac SM, Howard G, Blouin RA. Effect of leptin on cytochrome P-450, conjugation, and antioxidant enzymes in the *ob/ob* mouse. Drug Metab Dispos 1999;27:695-700.

61. Sastre J, Pallardo FV, Llopis J, Furukawa T, Vina JR, Vina J. Glutathione depletion by hyperphagia-induced obesity. Life Sci 1989;45:183-7.

62. Hug H, Strand S, Grambihler A, et al. Reactive oxygen intermediates are involved in the induction of CD95 ligand mRNA expression by cytostatic drugs in hepatoma cells. J Biol Chem 1997;272:28191-3.

63. Marchesini G, Brizi M, Morselli-Labate AM, et al. Association of nonalcoholic fatty liver disease with insulin resistance. Am J Med 1999;107: 450-5.

64. Reynet C, Kahn CR. Rad: a member of the Ras family overexpressed in muscle of type II diabetic humans. Science 1993;262:1441-4.

65. Maddux BA, Sbraccia P, Kumakura S, et al. Membrane glycoprotein PC-1 and insulin resistance in non-insulin-dependent diabetes mellitus. Nature 1995;373:448-51.

66. Cohen B, Novick D, Rubinstein M. Modulation of insulin activities by leptin. Science 1996;274:1185-8.

67. Boden G. Role of farty acids in the pathogenesis of insulin resistance and NIDDM. Diabetes 1997;46:3-10. [Erratum, Diabetes 1997;46:536.]
68. Hotamisligil GS, Peraldi SP, Budavari A, Ellis R, White MF, Spiegelman BM. IRS-1-mediated inhibition of insulin receptor tyrosine kinase activity in TNF-alpha- and obesity-induced insulin resistance. Science 1996; 271:665-8.

69. Fan C-Y, Pan J, Usuda N, Yeldandi AV, Rao MS, Reddy JK. Steatohepatitis, spontaneous peroxisome proliferation and liver tumors in mice lacking peroxisomal fatty acyl-CoA oxidase: implications for peroxisome proliferator-activated receptor alpha natural ligand metabolism. J Biol Chem 1998;273:15639-45.

70. Caldwell SH, Swerdlow RH, Khan EM, et al. Mitochondrial abnormalities in non-alcoholic steatohepatitis. J Hepatol 1999;31:430-4.

71. Sanyal AJ, Campbell-Sargent C, Mirshahi F, et al. Nonalcoholic steatohepatitis: association of insulin resistance and mitochondrial abnormalities. Gastroenterology 2001;120:1183-92.

72. Cortez-Pinto H, Chatham J, Chacko VP, Arnold C, Rashid A, Diehl AM. Alterations in liver ATP homeostasis in human nonalcoholic steato-hepatitis: a pilot study. JAMA 1999;282:1659-64.

73. Day CP, James OFW. Steatohepatitis: a tale of two "hits"? Gastroenterology 1998;114:842-5.

74. Van Ness MM, Diehl AM. Is liver biopsy useful in the evaluation of

1230 • N Engl J Med, Vol. 346, No. 16 • April 18, 2002 • www.nejm.org

patients with chronically elevated liver enzymes? Ann Intern Med 1989; 111:473-8.

75. Bellentani S, Saccoccio G, Costa G, et al. Drinking habits as cofactors of risk for alcohol induced liver damage. Gut 1997;41:845-50.

76. Bird GL, Williams R. Factors determining cirrhosis in alcoholic liver disease. Mol Aspects Med 1988;10:97-105.

77. Becker U, Deis A, Sorensen TI, et al. Prediction of risk of liver disease by alcohol intake, sex, and age: a prospective population study. Hepatology 1996;23:1025-9.

78. Dixon JB, Bhathal PS, O'Brien PE. Nonalcoholic fatty liver disease: predictors of nonalcoholic steatohepatitis and liver fibrosis in the severely obese. Gastroenterology 2001;121:91-100.

79. Andersen T, Gluud C, Franzmann MB, Christoffersen P. Hepatic effects of dietary weight loss in morbidly obese subjects. J Hepatol 1991;12: 224-9.

80. Adinolfi LE, Gambardella M, Andreana A, Tripodi MF, Utili R, Ruggiero G. Steatosis accelerates the progression of liver damage of chronic hepatitis C patients and correlates with specific HCV genotype and visceral obesity. Hepatology 2001;33:1358-64.

81. Charlton M, Kasparova P, Weston S, et al. Frequency of nonalcoholic steatohepatitis as a cause of advanced liver disease. Liver Transpl 2001;7: 608-14.

82. Palmer M, Schaffner F. Effect of weight reduction on hepatic abnormalities in overweight patients. Gastroenterology 1990;99:1408-13.

83. Eriksson S, Eriksson KF, Bondesson L. Nonalcoholic steatohepatitis in obesity: a reversible condition. Acta Med Scand 1986;220:83-8.

84. Ueno T, Sugawara H, Sujaku K, et al. Therapeutic effects of restricted diet and exercise in obese patients with fatty liver. J Hepatol 1997;27:103-7.
85. Vajro P, Fontanella A, Perna C, Orso G, Tedesco M, De Vincenzo A. Persistent hyperaminotransferasemia resolving after weight reduction in obese children. J Pediatr 1994;125:239-41.

86. Rozental P, Biava C, Spencer H, Zimmerman HJ. Liver morphology and function tests in obesity and during total starvation. Am J Dig Dis 1967;12:198-208.

87. Drenick EJ, Simmons F, Murphy JF. Effect on hepatic morphology of treatment of obesity by fasting, reducing diets and small-bowel bypass. N Engl J Med 1970;282:829-34.

88. Basaranoglu M, Acbay O, Sonsuz A. A controlled trial of gemfibrozil in the treatment of patients with nonalcoholic steatohepatitis. J Hepatol 1999;31:384.

89. Lavine JE. Vitamin E treatment of nonalcoholic steatohepatitis in children: a pilot study. J Pediatr 2000;136:734-8.

90. Marchesini G, Brizi M, Bianchi G, Tomassetti S, Zoli M, Melchionda N. Metformin in non-alcoholic steatohepatitis. Lancet 2001;358:893-4.

91. Laurin J, Lindor KD, Crippin JS, et al. Ursodeoxycholic acid or clofibrate in the treatment of non-alcoholic-induced steatohepatitis: a pilot study. Hepatology 1996;23:1464-7.

92. Abdelmalek M, Angulo P, Jorgensen RA, Sylvestre PB, Lindor KD. Betaine, a promising new agent for patients with nonalcoholic steatohepatitis: results of a pilot study. Am J Gastroenterol 2001;96:2711-7.
93. Hasegawa T, Yoneda M, Nakamura K, Makino I, Terano A. Plasma

93. Hasegawa T, Yoneda M, Nakamura K, Makino I, Terano A. Plasma transforming growth factor- β l level and efficacy of α -tocopherol in patients with non-alcoholic steatohepatitis: a pilot study. Aliment Pharmacol Ther 2001;15:1667-72.

94. Caldwell SH, Hespenheide EE, Redick JA, Iezzoni JC, Battle EH, Sheppard BL. A pilot study of a thiazolidinedione, troglitazone, in nonal-coholic steatohepatitis. Am J Gastroenterol 2001;96:519-25.

95. Contos MJ, Cales W, Sterling RK, et al. Development of nonalcoholic fatty liver disease after orthotopic liver transplantation for cryptogenic cirrhosis. Liver Transpl 2001;7:363-73.

Copyright © 2002 Massachusetts Medical Society.

RECEIVE THE JOURNAL'S TABLE OF CONTENTS EACH WEEK BY E-MAIL

To receive the table of contents of the *New England Journal of Medicine* by e-mail every Wednesday evening and access our archives of research articles (>6 months old), you can sign up through our Web site at: http://www.nejm.org